

Report ID: 5f8352ff

Ref: XR-2025-7025

Patient Information

Patient Name: b•p'p'p'
Patient ID: a2c7aba5
Age: 33 years
Gender: Male
View Position: PA
Examination Date: 6/3/2025

Physician Information

Physician Name: salahradwan965
Specialty: Radiology
License No.: MED-12345
Contact: salahradwan965@gmail.com

X-ray Images

Atelectasis (56%)

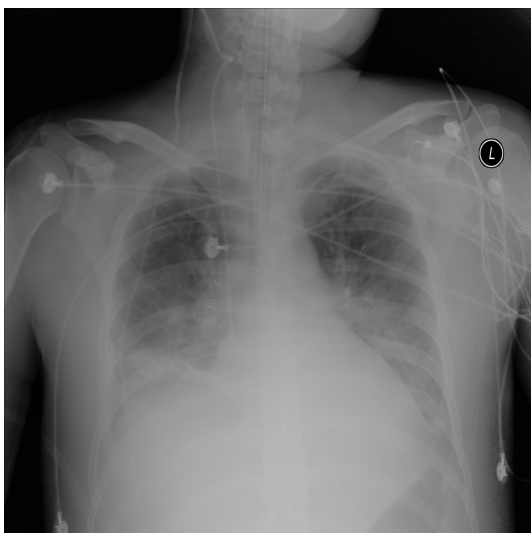

Original X-ray

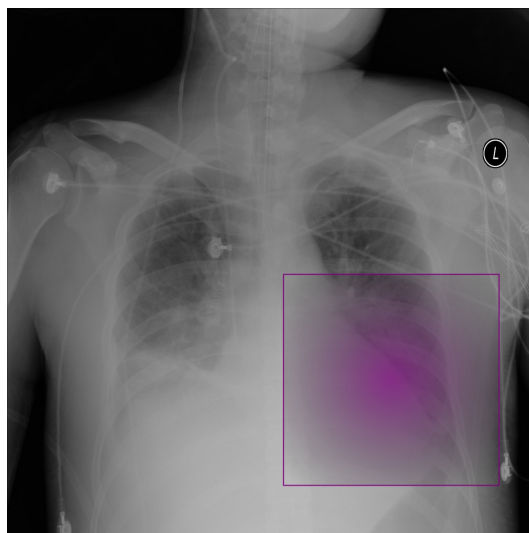

Heatmap: Atelectasis

Findings: Atelectasis detected with 56% probability



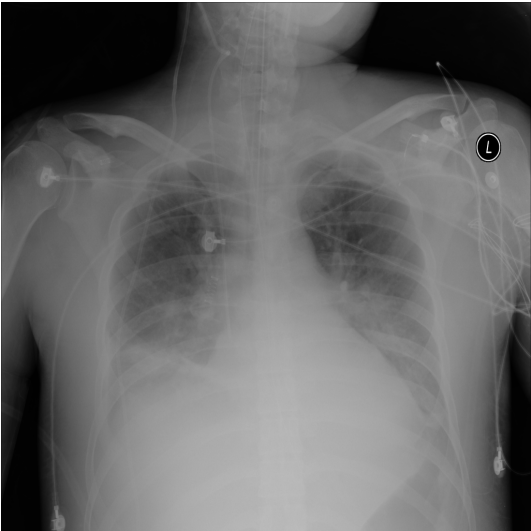

Original X-ray



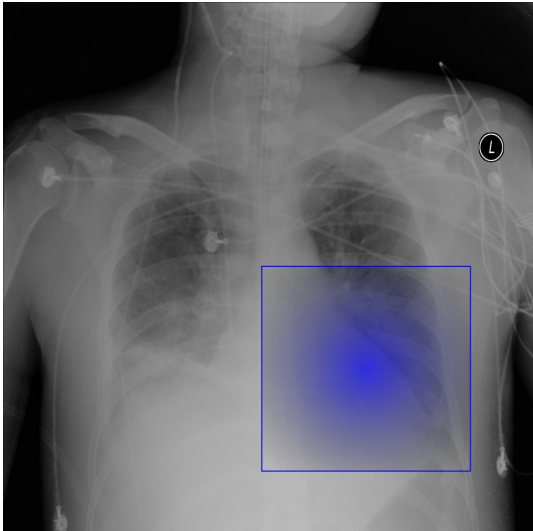

Heatmap: Effusion

Findings: Effusion detected with 60% probability

Analysis Results

Finding	Probability	Severity
Consolidation	60%	Moderate
Effusion	60%	Moderate
Atelectasis	56%	Moderate

Finding	Probability	Severity
Infiltration	18%	Low
Pneumonia	18%	Low
Edema	10%	Low
Cardiomegaly	9%	Low
Mass	7%	Low
Emphysema	6%	Low
Pneumothorax	6%	Low
Nodule	6%	Low
Pleural_Thickening	4%	Low
Fibrosis	3%	Low
Hernia	2%	Low
No Finding	0%	Low

Clinical Impression

No clinical notes provided.

Recommendations

- Routine follow-up in 3-6 months recommended.
- Monitor for any changes in symptoms.
- Consider lifestyle modifications as appropriate.

Physician's Signature

Date